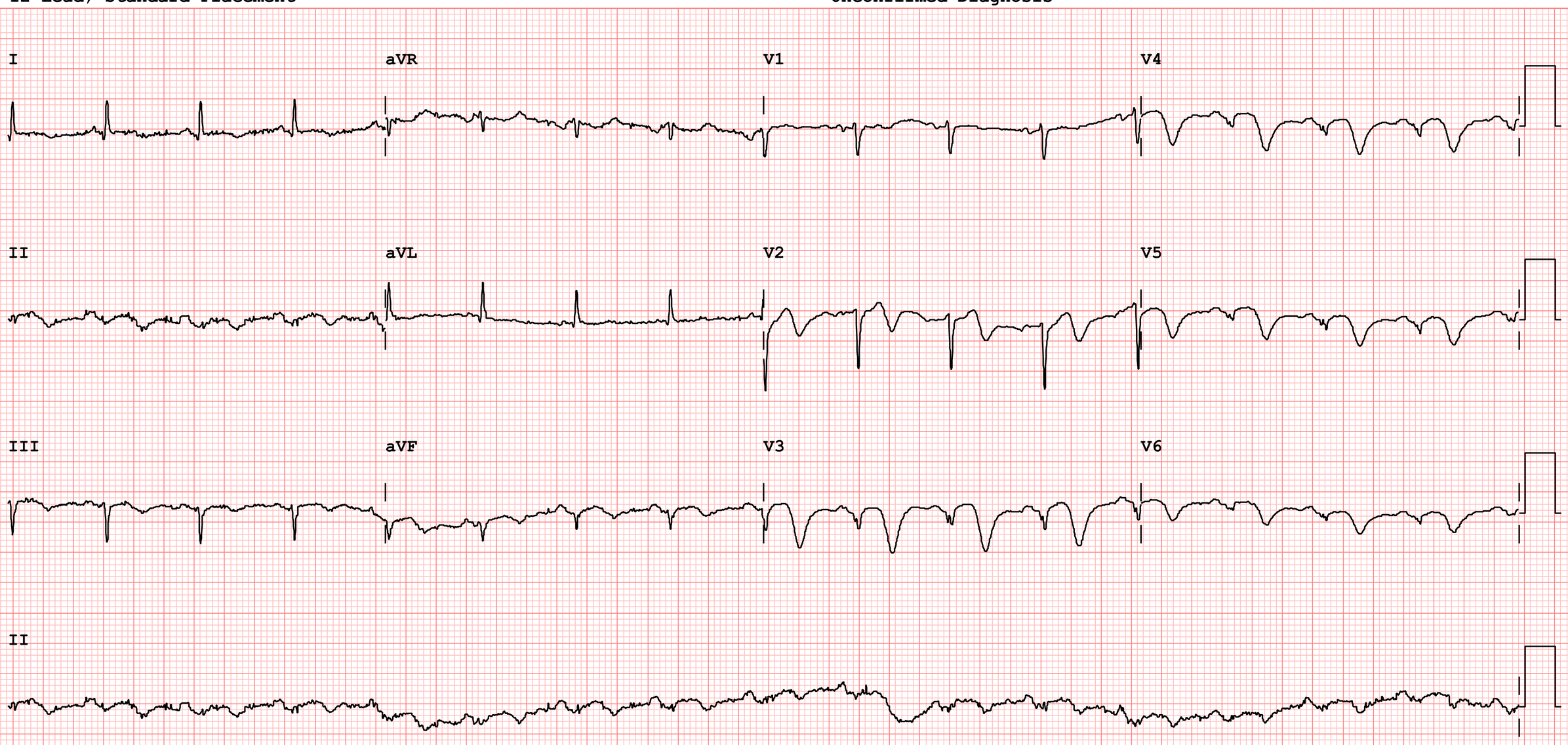
BASANI YADAGIRI 29/07/2024 11:32:25

75 Years Male SRINIVASA HEART CENTRE,HNK,WGL.

Rate	97	. SINUS RHYTHM	normal P axis, V-rate 50- 99
RR	619	. BORDERLINE SHORT PR INTERVAL	PR int <120mS
PR	114	. LEFT AXIS DEVIATION	QRS axis (-30,-90)
QRSD	75	. ANTEROLATERAL INFARCT, AGE INDETERMINATE	Q >35mS, flat/neg T, V3-V6,I,aVL
QT	399	. ABNORMAL T, PROBABLE ISCHEMIA, LATERAL LEADS	T <-0.50mV, I aVL V5 V6
QTcB	507	. ST ELEVATION, CONSIDER INFERIOR INJURY	ST >0.08mV, II III aVF
QTcF	468	. PROLONGED QT INTERVAL	QTc >500mS
--AXIS--			
P	55		
QRS	-36		
T	155		

- ABNORMAL ECG -

12 Lead; Standard Placement Unconfirmed Diagnosis



Device: Speed: 25 mm/sec Limb: 10 mm/mV Chest: 10.0 mm/mV F 60~ 0.15-150 Hz 100B CL P?